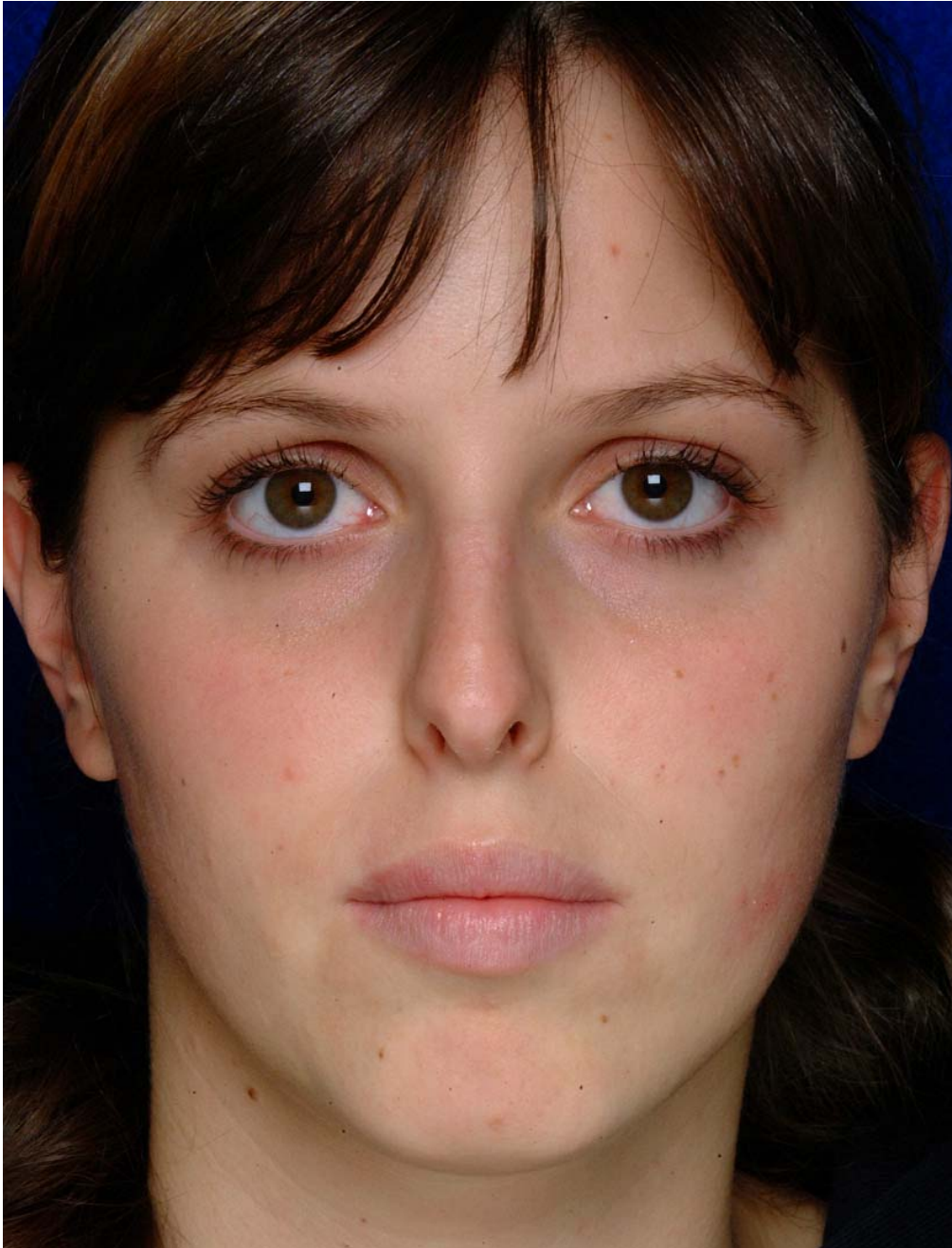
Clinical case n° 2
Fig. 2-01 frontal view



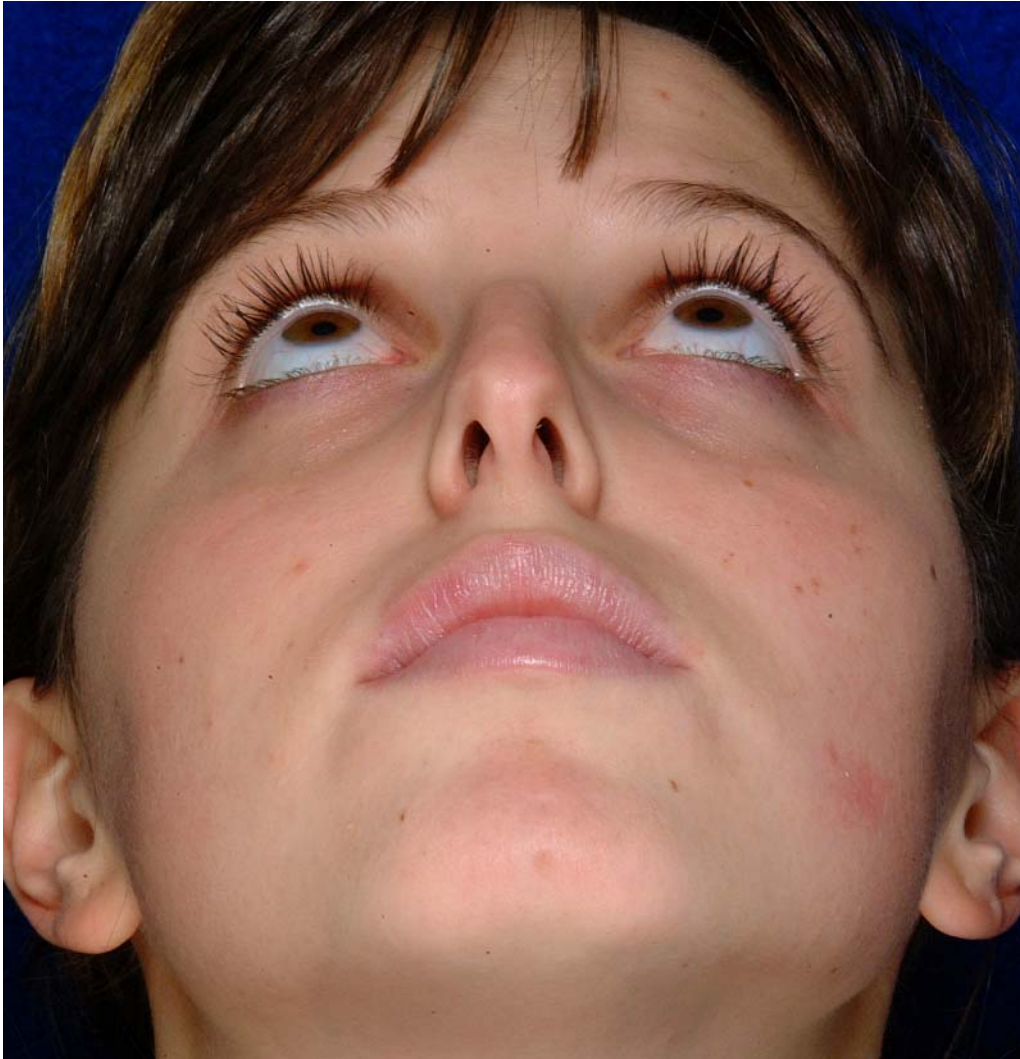

Clinical case n° 2
Fig. 2-02 frontal while smiling



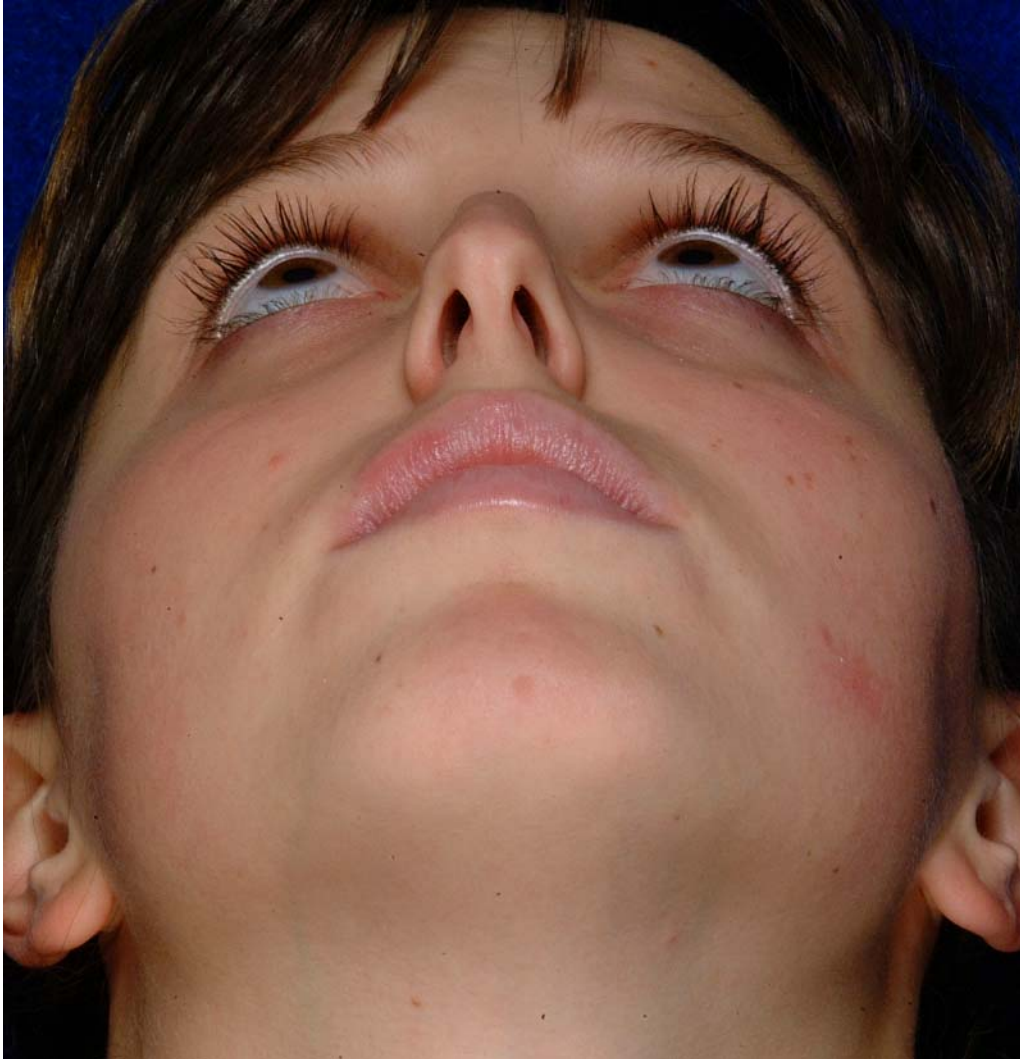

Clinical case n° 2
Fig. 2-03 basal view



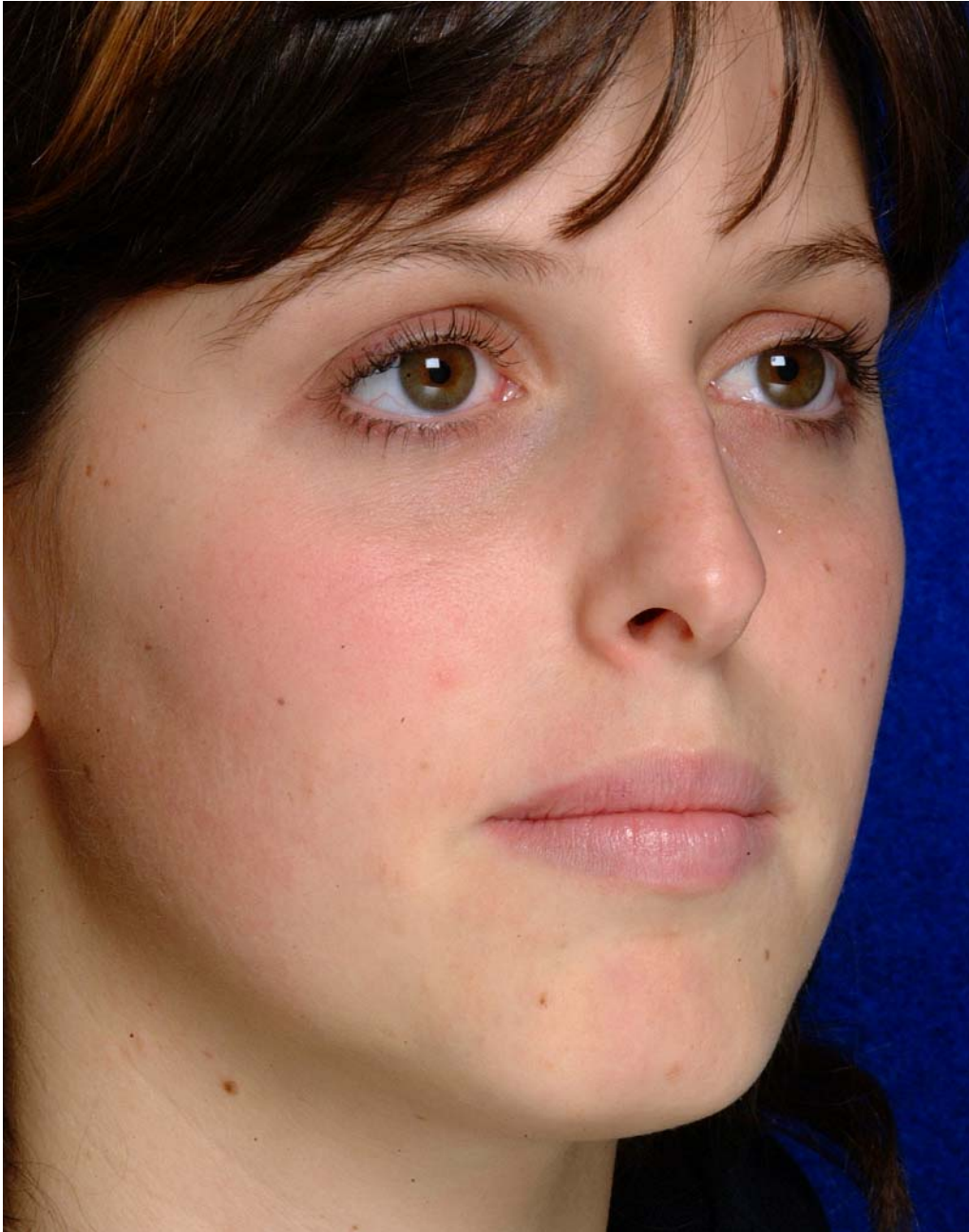

Clinical case n° 2
Fig. 2-04 oblique right view



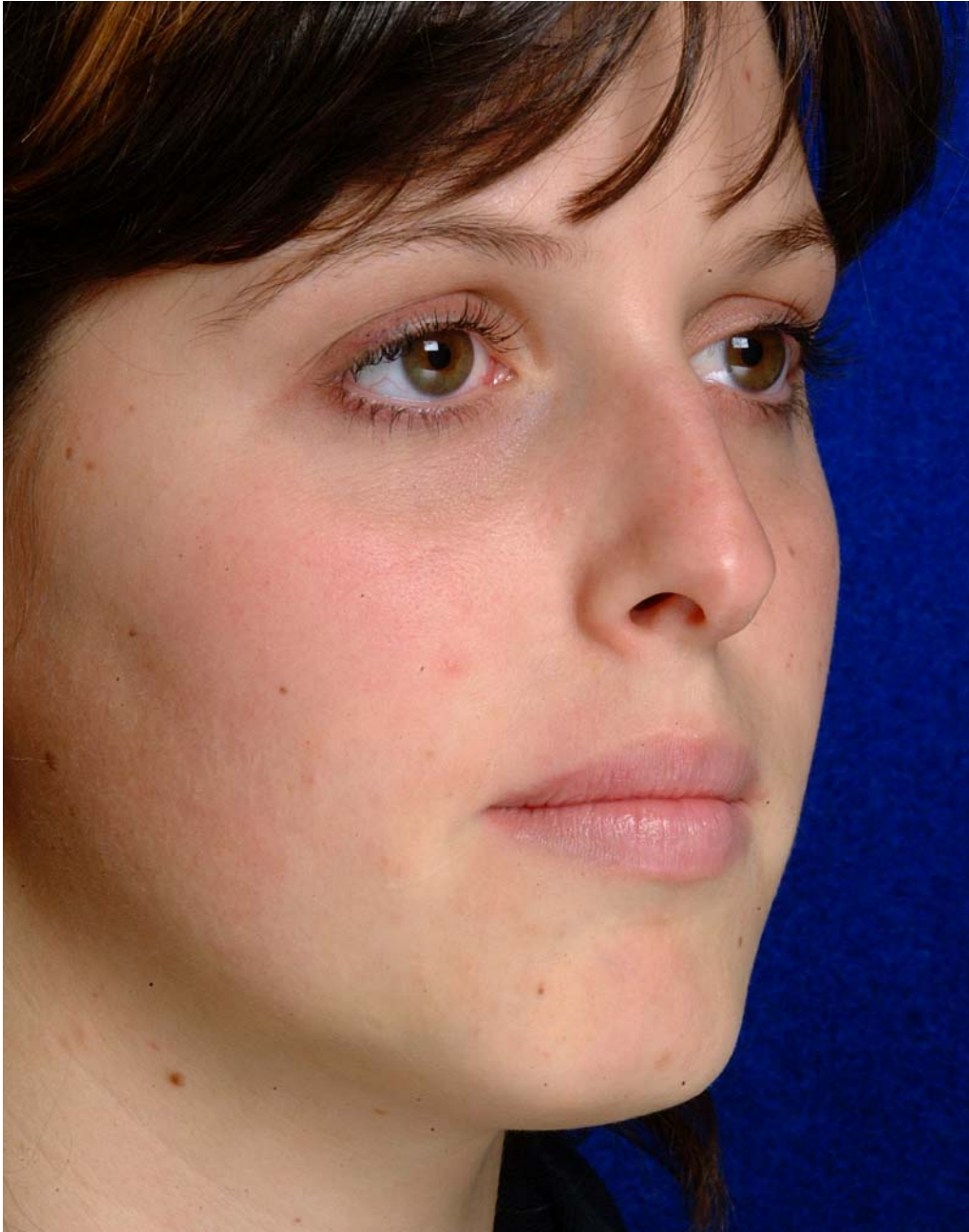

Clinical case n° 2
Fig. 2-05 oblique right view



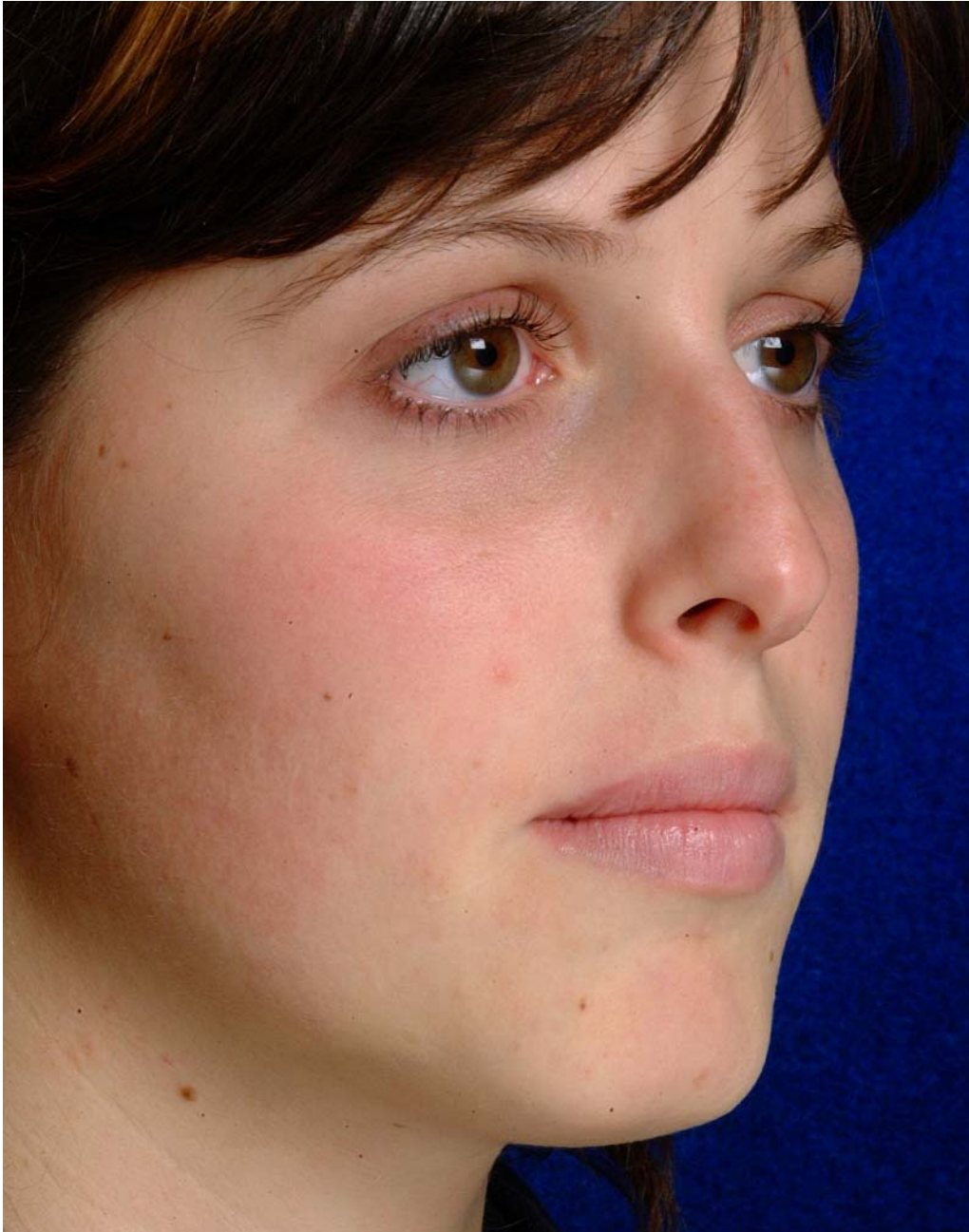

Clinical case n° 2
Fig. 2-06 foblique right view



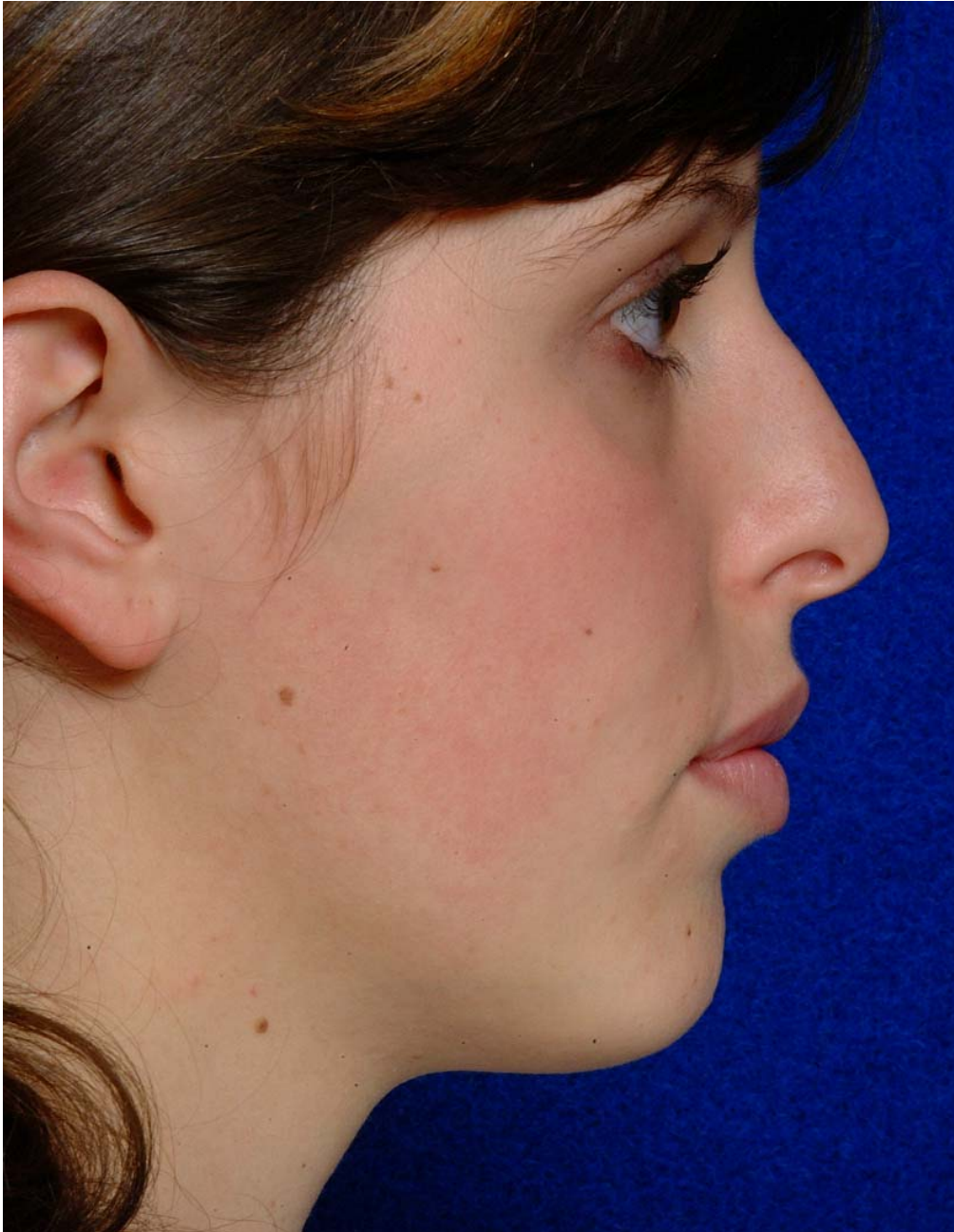

Clinical case n° 2
Fig. 2-07 profile right view



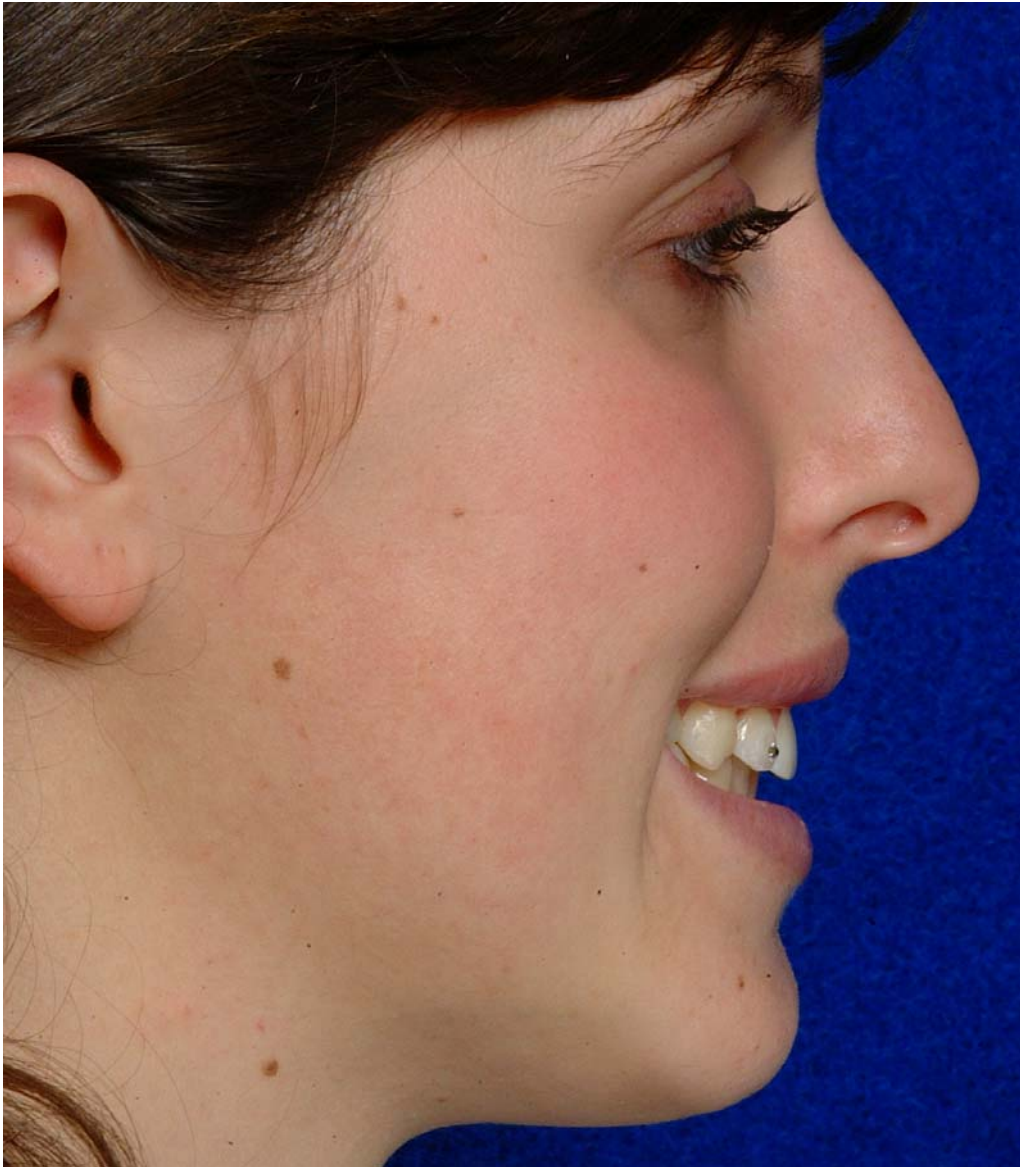

Clinical case n° 2
Fig. 2-08 profile while smiling